**Brief Communication** 



# Frequency of Eye Symptoms in COVID-19 Patients in a Tertiary Care Hospital

Nida Armoghan Khan<sup>1</sup>, Fahmina Nazir<sup>2</sup>, Muhammad Awais Tahir<sup>3</sup> Hafiz Muhammad Jahanzaib<sup>4</sup>. Sadia Nazir<sup>5</sup> 1-4 Pakistan Institute of Medical Sciences, 5 Federal Government Poly Clinic Hospital

### **ABSTRACT**

We present frequency of ocular symptoms in COVID-19 patients in Pakistan Institute of Medical Sciences (PIMS), Islamabad. A total of 333 admitted patients with laboratory-confirmed SARS-CoV-2 infection were included. Patients were enquired and examined for any ocular symptoms that developed along with COVID-19. The results were stratified by sex, age, comorbidities, High Resolution CT (HRCT) and condition of conjunctiva. Data was analyzed using SPSS 28.0.1.1. Chi square test was performed to measure the p value of the reported eye symptoms. Out of the 333, 81 subjects fulfilled the inclusion criteria. Forty-six patients (56%) were females and 52 patients out of 81 (64.2%) reported redness of conjunctiva. A positive relationship between the COVID-19 and the frequency of eye symptoms was observed with p value of 0.001. A weak positive correlation between HRCT and conjunctiva was found through bivariate analysis (0.132).

Key Words: COVID-19, SARS-CoV-2, Conjunctivitis.

How to Cite this Article: Khan NA, Nazir F, Tahir MA, Jahanzaib HM, Nazir S. Frequency of Eye Symptoms in COVID-19 Patients in A Tertiary Care Hospital. Pak J Ophthalmol. 2023;39(3):266-269.

**Doi:**10.36351/pjo.v39i3.1500

Correspondence: Fahmina Nazir Pakistan Institute of Medical Sciences Email: fahmina@outlook.com

Received: September 9, 2023 Accepted: March 30, 2023

## INTRODUCTION

A plethora of symptoms have been associated with COVID-19 since the onset of the pandemic back in 2019. Some of the most recurrent ones include and are not limited to fever, loss of sense of smell and taste, respiratory problems, gastrointestinal and neurological issues. Numerous studies conducted across the globe revealed that this highly contagious virus also causes eye symptoms in its early stages of infection with conjunctivitis being the most prevalent one in humans.<sup>2</sup>

Some of the common ocular manifestations of the coronavirus include dry eyes, redness, itching, pain, photophobia, and congested conjunctiva.<sup>3</sup> At times, these ocular manifestations are so subtle that the healthcare professionals might miss them. Multiple

studies suggested that the eye symptoms were reported in the initial phases of the disease.<sup>4,5</sup> This study was conducted to highlight the importance of detecting ocular manifestations of COVID at an early stage which can help healthcare professionals to adopt safety measures more thoroughly.

# **METHODS**

A cross-sectional observational study was conducted at Ophthalmology department of Pakistan Institute of Medical Sciences (PIMS), Islamabad. The study was approved by the Institutional Ethical Committee of PIMS, Islamabad. Informed consent was taken in written form from all of the participants of the study. There were 333 patients with laboratory-confirmed SARS-CoV-2 infection admitted in the hospital, from January 2021 to May 2021. All were older than 20 years and had no previous history of coronavirus infection. People with any pre-existing anterior segment pathology, pregnant females, and ICUadmitted patients were excluded from the study. The confidence interval was set as 95% with 10% absolute precision. PCR test and HRCT of chest were

performed to confirm the diagnosis. Eighty-one patients fulfilled the inclusion criteria. Data included age, gender, medical history, COVID status, HRCT for chest, eye symptoms with special emphasis on conjunctival condition were recorded in a self-designed proforma. Data was analyzed using SPSS 28.0.1.1. Quantitative variables like age and duration of illness were described as frequencies and percentages.

## RESULTS

Out of 81 patients, there were 46 females and 35 males. Mean age was  $44.05 \pm 14.79$  and mean duration of illness was  $13.23 \pm 7.03$ . Further distribution based on positive PCR positive for coronavirus and HRCT for chest is shown in Table 1.

**Table 1:** Distribution of patients based on gender, PCR and HRCT chest.

| Variable<br>Gender | PCR<br>Positive | HRCT Chest Suggestive<br>of COVID-19 |
|--------------------|-----------------|--------------------------------------|
| Male               | 25              | 10                                   |
| Female             | 35              | 11                                   |

The patients with reported abnormal HRCT scans were > 25 years of age. The duration of illness for these patients ranged between 3-20 days. Frequency of patients who reported ocular features was 64.2% (n = 52). While 35.8% (n = 29) did not show any clinical signs or symptoms (p value = 0.001).

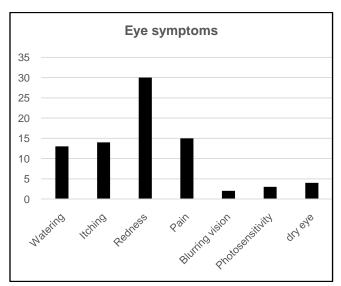

Figure 1: Ocular signs and symptoms in COVID-19 disease.

For the reported symptoms, the frequency of redness, pain, itching, and watering were the highest; 37, 18, 17, and 16 respectively. Whereas dry eye and photosensitivity, and blurring vision was reported in 5, 4, and 3 patients respectively. Frequency of the symptoms given as percent and cumulative percent showed a 100% eye symptoms observation in COVID-19 patients. The p value was 0.001.

# **DISCUSSION**

Based on the current findings, it is important to wear eye protection to avoid spread of virus. Once the virus enters through the eye, it gains access to the respiratory tract via lacrimal passage. Respiratory tract infections have proven to be the most fatal in the COVID-19.<sup>6</sup> Treating patients with right approach in early stages of the disease is necessary as conjunctivitis due to COVID-19 can lead to a number of serious problems including breathlessness, probable shedding of virus in tears, fever, and cough.<sup>7</sup>

Ocular findings have been frequently reported in the COVID patients around the globe. <sup>8,9</sup> After performing chi square test on various factors including age, HRCT for chest, comorbidities, conjunctiva, and eye symptoms, it was deduced that only HRCT and conjunctiva had positive correlation (weak i.e., 0.132) with each other as evidenced by bivariate analysis. Another study reported the transfer of respiratory droplets from the infected persons to the ocular surface of the healthy individual. <sup>10</sup> From the eyes; it can spread to lungs causing respiratory manifestations at a later stage.

Conjunctival congestion has been previously reported in numerous studies.<sup>11,12</sup> More than six types of eye symptoms including dry eyes, itching, redness, watering, pain and photosensitivity were observed in the patients under study. Dry eyes being one of the initial COVID symptoms was also reported by patients.<sup>13,14</sup>

Limitation of this study was a cross sectional design without any comparison. However, it can be used to design further research on conjunctival swabs.

## **CONCLUSION**

Ocular manifestations are one of the most common early symptoms of SARS-CoV-2 infection. It suggests that eyes are probable route through which the virus gains entry into the respiratory tract. This reiterates the importance of using eye protection for healthcare workers.

**Conflict of Interest:** Authors declared no conflict of interest.

# **Ethical Approval**

The study was approved by the Institutional review board/Ethical review board (F.1-1/2015/ERB/SZABMU/735).

#### ACKNOWLEDGEMENT

The authors(s) are thankful to the department of Ophthalmology, PIMS, Islamabad for their cooperation.

#### REFERENCES

- Garg R, Jain R, Sodani A, Chouksey D, Dosi R, Athale S, et al. Neurological symptoms as initial manifestation of Covid-19 - An observational study. Ann Indian Acad Neurol. 2020;23(4):482-486. Doi: 10.4103%2Faian.AIAN 560 20
- Sindhuja K, Lomi N, Asif MI, Tandon R. Clinical profile and prevalence of conjunctivitis in mild COVID-19 patients in a tertiary care COVID-19 hospital: A retrospective cross-sectional study. Indian J Ophthalmol. 2020;68(8):1546-1550.
   Doi: 10.4103/ijo.IJO\_1319\_20. PMID: 32709772;
  - PMCID: PMC7640841.

    Domínguez-Varela IA, Rodríguez-Gutiérrez LA,
- 3. Dominguez-Varela IA, Rodriguez-Gutierrez LA, Morales-Mancillas NR, Barrera-Sánchez M, Macías-Rodríguez Y, Valdez-García JE. COVID-19 and the eye: a review. Infect Dis (Lond). 2021;53(6):399-403.

  Doi: 10.1080/23744235.2021.1882697.

Epub 2021 Feb 10. PMID: 33566704.

- Saldanha IJ, Petris R, Makara M, Channa P, Akpek EK. Impact of the COVID-19 pandemic on eye strain and dry eye symptoms. Ocul Surf. 2021;22:38-46.
   Doi: 10.1016/j.jtos.2021.06.004. Epub 2021 Jun 13. PMID: 34133976; PMCID: PMC8462938.
- Gangaputra SS, Patel SN. Ocular Symptoms among Nonhospitalized Patients Who Underwent COVID-19 Testing. Ophthalmology. 2020;127(10):1425-1427.
   Doi: 10.1016/j.ophtha.2020.06.037. Epub 2020 Jun 22. PMID: 32585259; PMCID: PMC7308009.
- Baig AM. Computing the Effects of SARS-CoV-2 on Respiration Regulatory Mechanisms in COVID-19. ACS Chem Neurosci. 2020;11(16):2416-2421.
   Doi: 10.1021/acschemneuro.0c00349. Epub 2020 Aug 11. PMID: 32600045; PMCID: PMC7422910.

- 7. **Shetty R, D'Souza S, Lalgudi VG.** What ophthalmologists should know about conjunctivitis in the COVID-19 pandemic? Indian J Ophthalmol. 2020;**68(5):**683-687. Doi: 10.4103/ijo.IJO\_869\_20. PMID: 32317428; PMCID: PMC7350483.
- 8. Nasiri N, Sharifi H, Bazrafshan A, Noori A, Karamouzian M, Sharifi A, et al. Ocular manifestations of COVID-19: a systematic review and meta-analysis. J Ophthalmic Vis Res. 2021;16(1):103-112. Doi: 10.18502%2Fjovr.v16i1.8256
- 9. **Ozturker ZK.** Conjunctivitis as sole symptom of COVID-19: A case report and review of literature. 2021;**31**(2):NP145-NP50.

Doi: 10.1177/1120672120946287

- 10. Hassan M, Mustafa F, Syed F, Mustafa A, Mushtaq HF, Khan NU, et al. Ocular surface: A route for SARS CoV-2 transmission-A case report. 2021;2(4):139-140. Doi: 10.1016/j.hest.2021.09.003
- 11. Loffredo L, Pacella F, Pacella E, Tiscione G, Oliva A, Violi F. Conjunctivitis and COVID-19: A meta-analysis. J Med Virol. 2020;92(9):1413-1414. Doi: 10.1002/jmv.25938. Epub 2020 May 22. PMID: 32330304; PMCID: PMC7264785.
- 12. Güemes-Villahoz N, Burgos-Blasco B, García-Feijoó J, Sáenz-Francés F, Arriola-Villalobos P, Martinez-de-la-Casa JM, et al. Conjunctivitis in COVID-19 patients: frequency and clinical presentation. Graefes Arch Clin Exp Ophthalmol. 2020;258(11):2501-2507. Doi: 10.1007/s00417-020-04916-0. Epub 2020 Aug. 29. PMID: 32860573; PMCID: PMC7455778
- 13. Wu P, Duan F, Luo C, Liu Q, Qu X, Liang L, et al. Characteristics of Ocular Findings of Patients With Coronavirus Disease 2019 (COVID-19) in Hubei Province, China. JAMA Ophthalmol. 2020;138(5):575-578. Doi: 10.1001/jamaophthalmol.2020.1291. PMID: 32232433; PMCID: PMC7110919.
- 14. **Koh S, Rhee MK.** COVID-19 and Dry Eye. Eye Contact Lens. 2021;**47**(**6**):317-322.

Doi: 10.1097/ICL.00000000000000797.

PMID: 33990103.

# **Authors' Designation and Contribution**

Nida Armoghan Khan; Resident: Concepts, Design, Literature Search, Data Acquisition, Data Analysis, Statistical Analysis, Manuscript Review.

Fahmina Nazir; Resident: Concepts, Design, Literature Search, Data Acquisition, Statistical Analysis, Manuscript Preparation, Manuscript Review.

Muhammad Awais Tahir; Resident: Concepts, Literature Search, Data Acquisition, Manuscript Preparation, Manuscript Review. Hafiz Muhammad Jahanzaib: Postgraduate Resident: *Design, Literature Search, Data Acquisition, Data Analysis, Manuscript Editing.*  Sadia Nazir; Medical Officer: Design, Literature Search, Data Acquisition, Manuscript Editing, Manuscript Review.

